Slide 1
Pyramidal Decussation



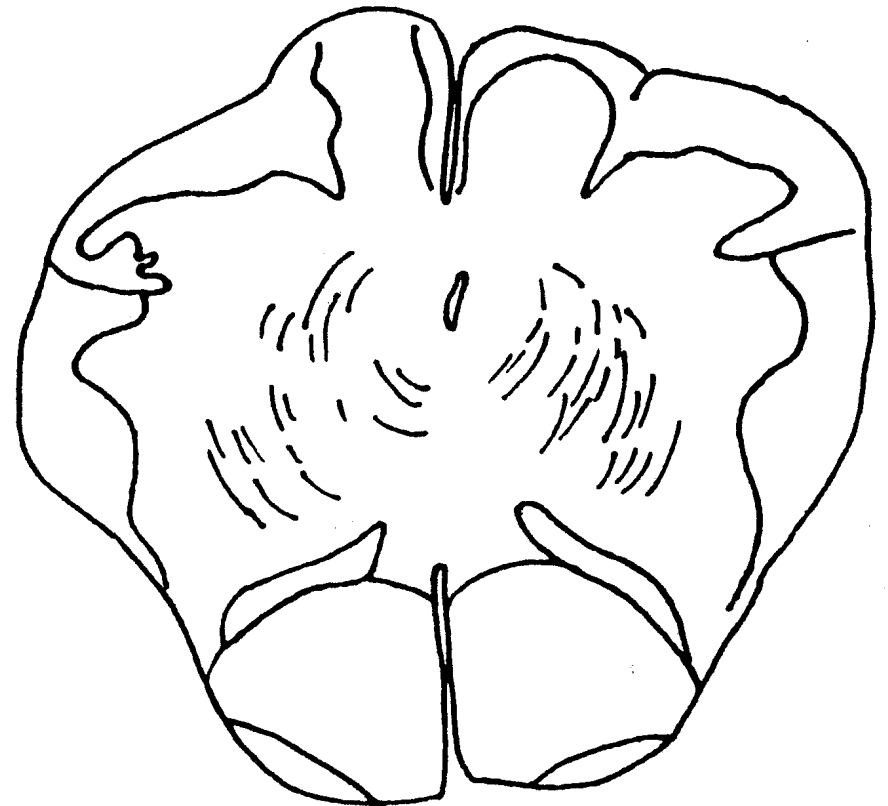

Slide 3,5
Dorsal Column Nuclei



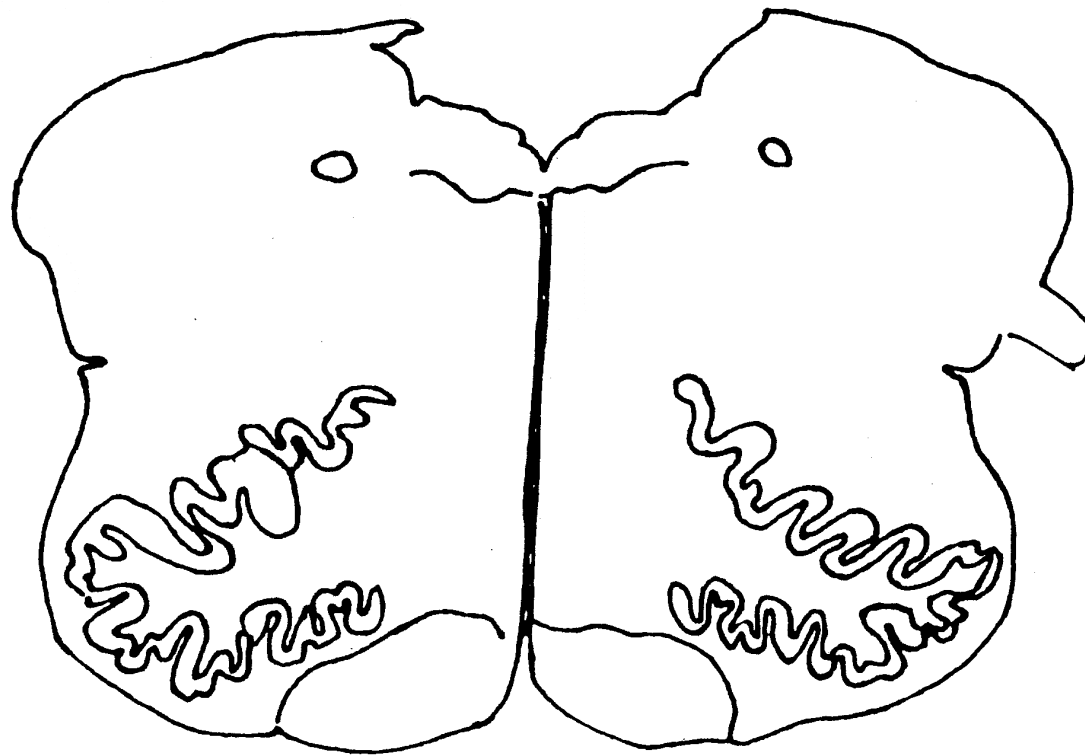

Slide 7
Hypoglossal Nuclei



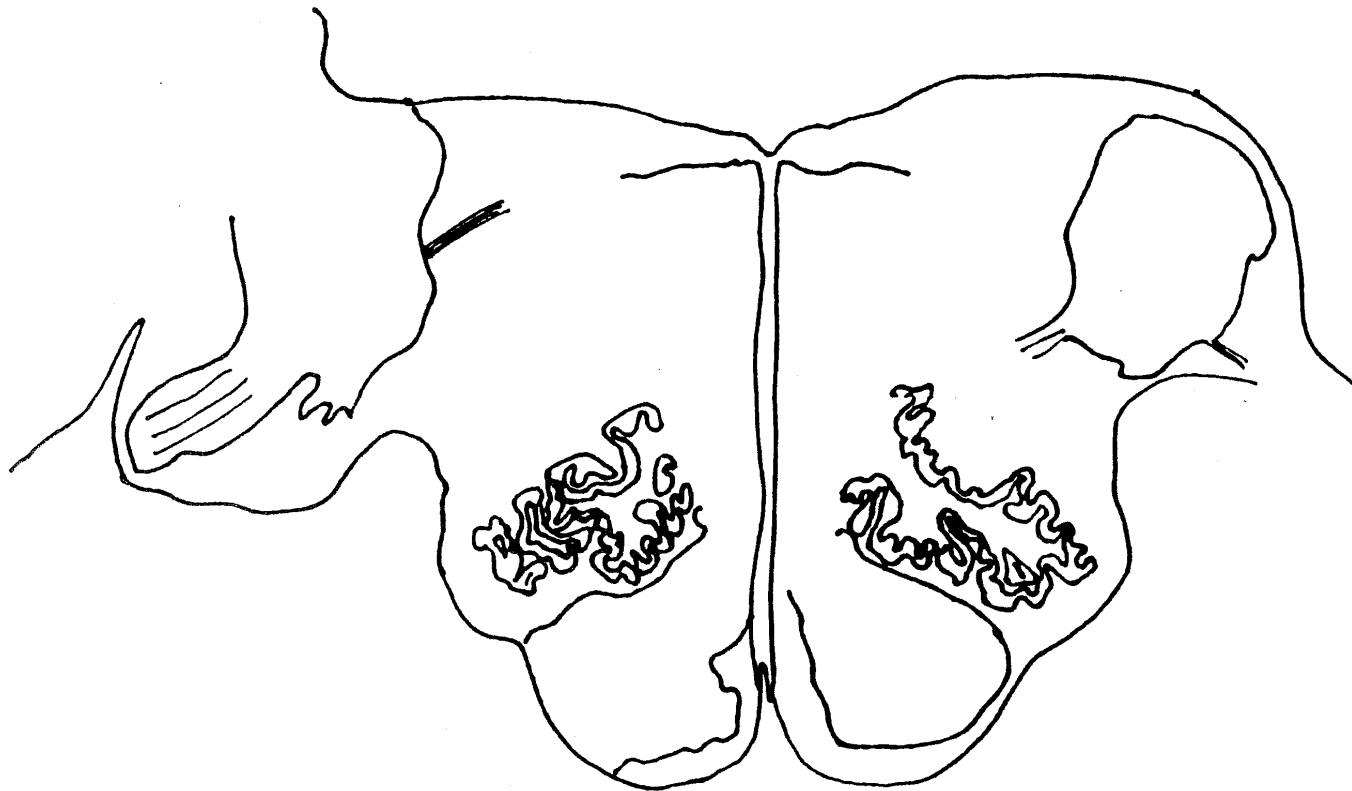

Slide 9
Cranial Nerve VIII



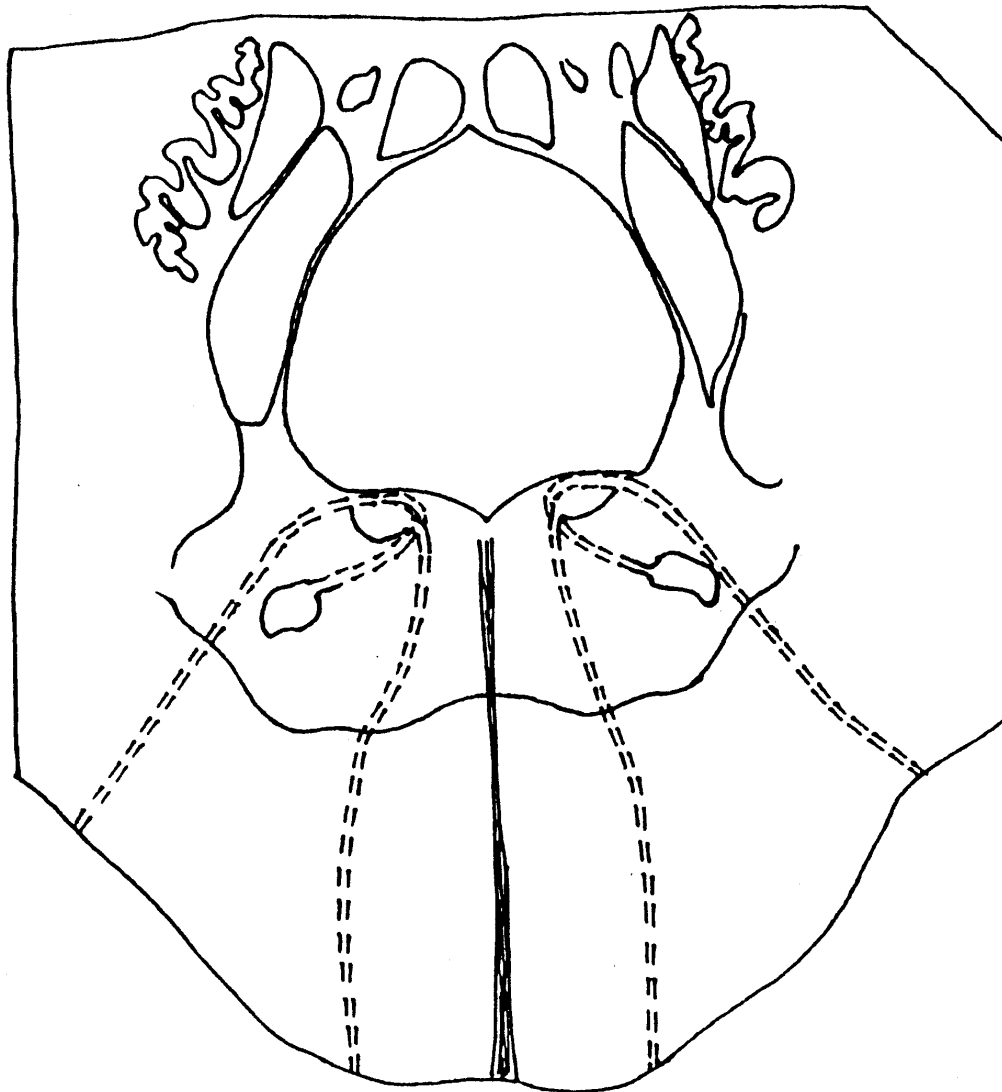

Slide 12
Abducens and Facial Nuclei



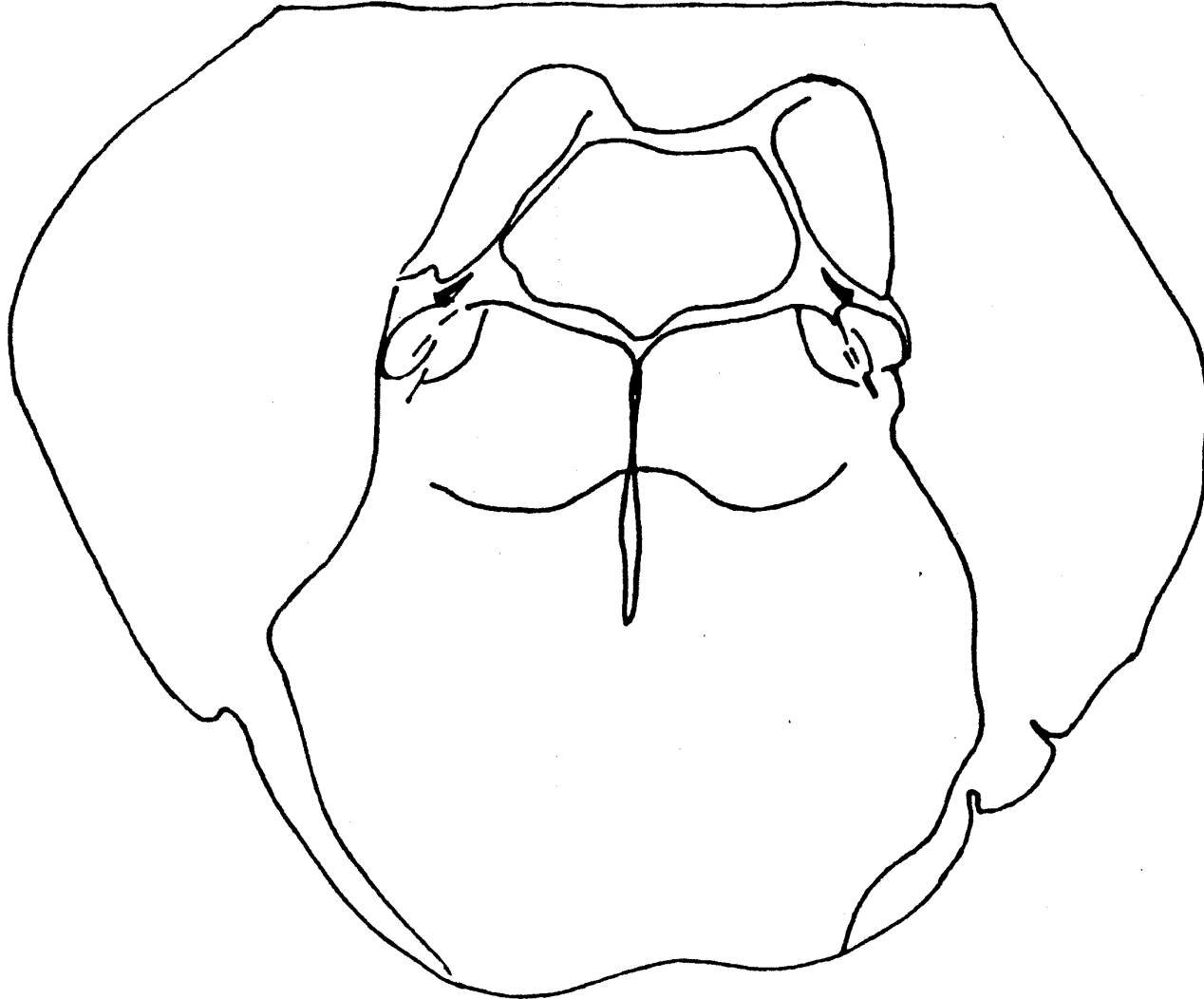

Slide 17
Trigeminal Motor Nucleus



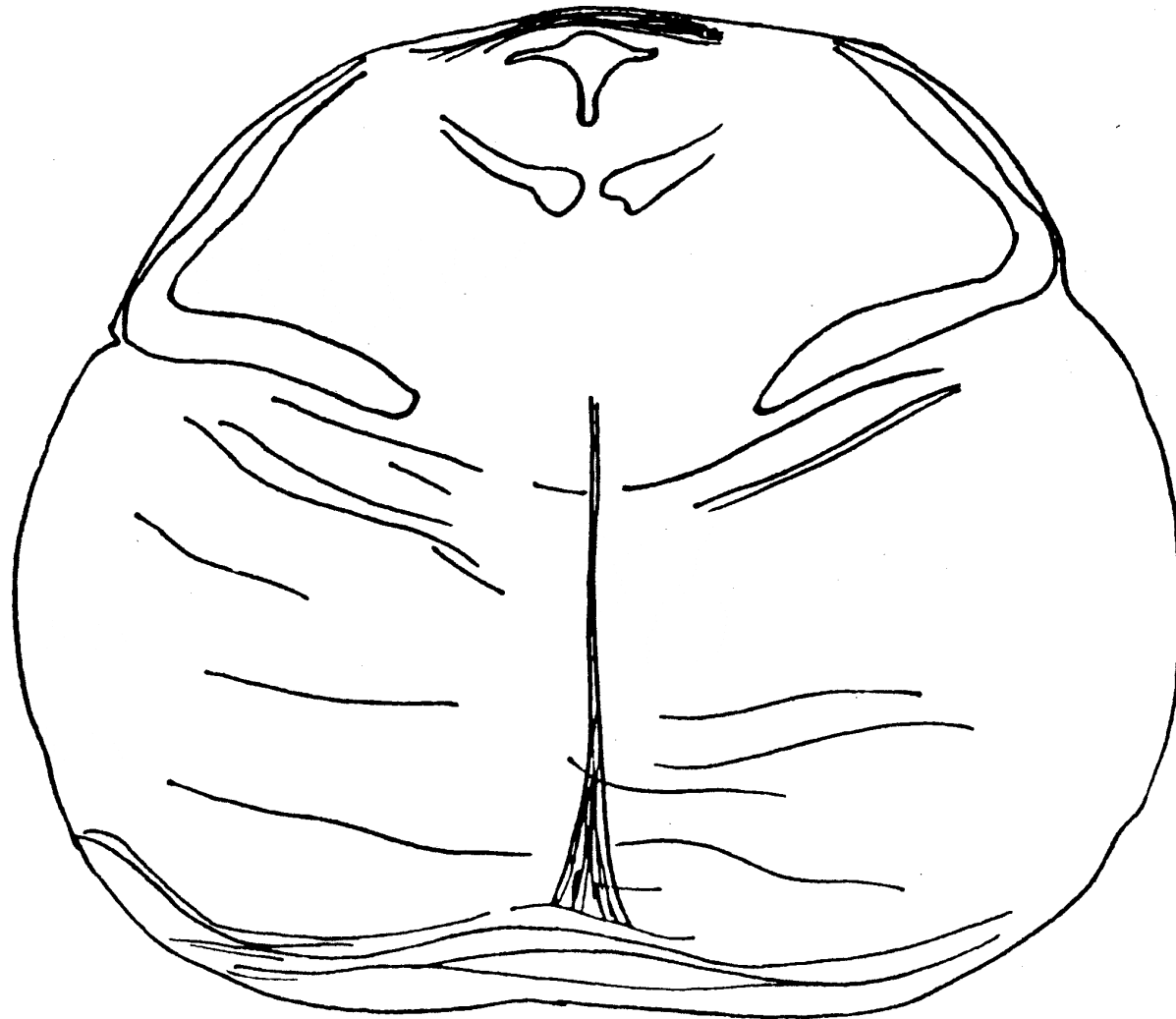

Slide 19
Decussation of Cranial Nerve IV



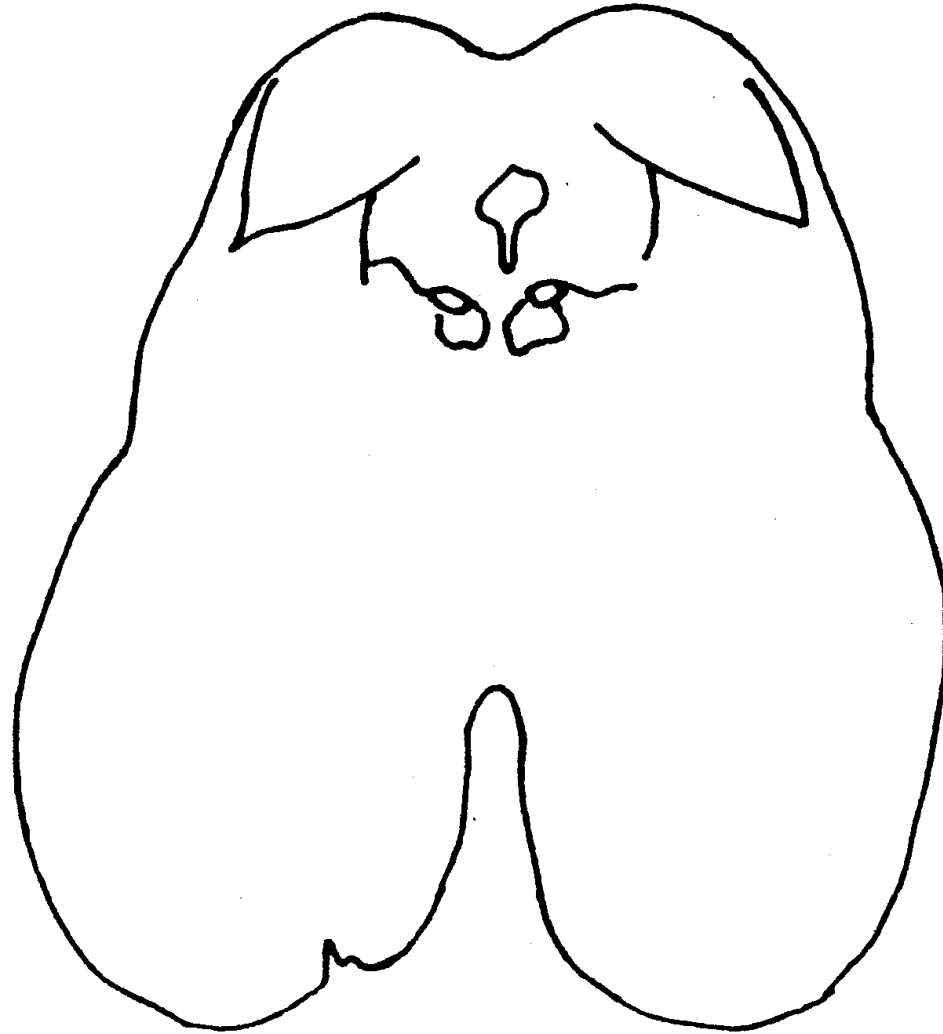

Slide 23
Inferior Colliculus



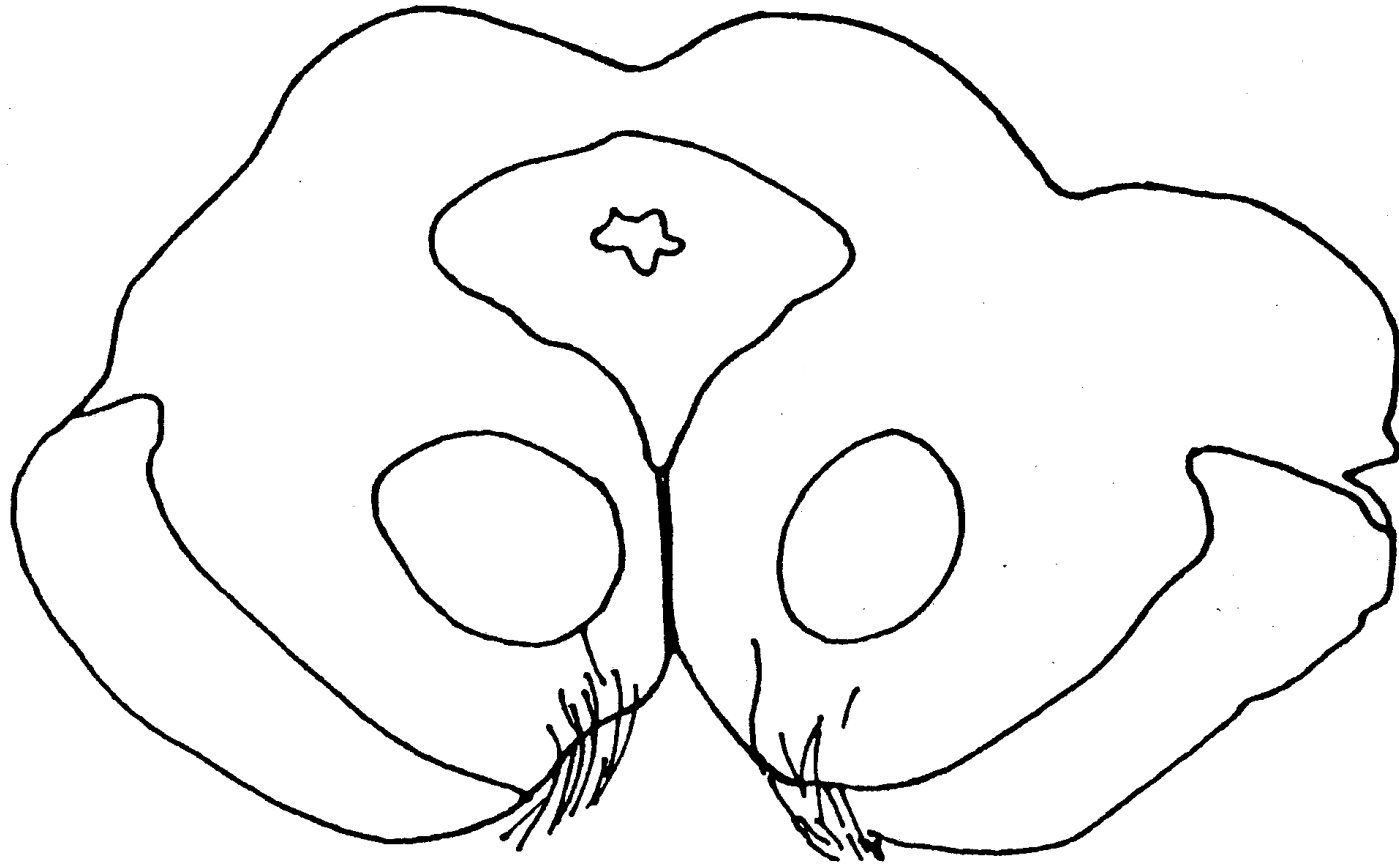

Slide 26
Superior Colliculus

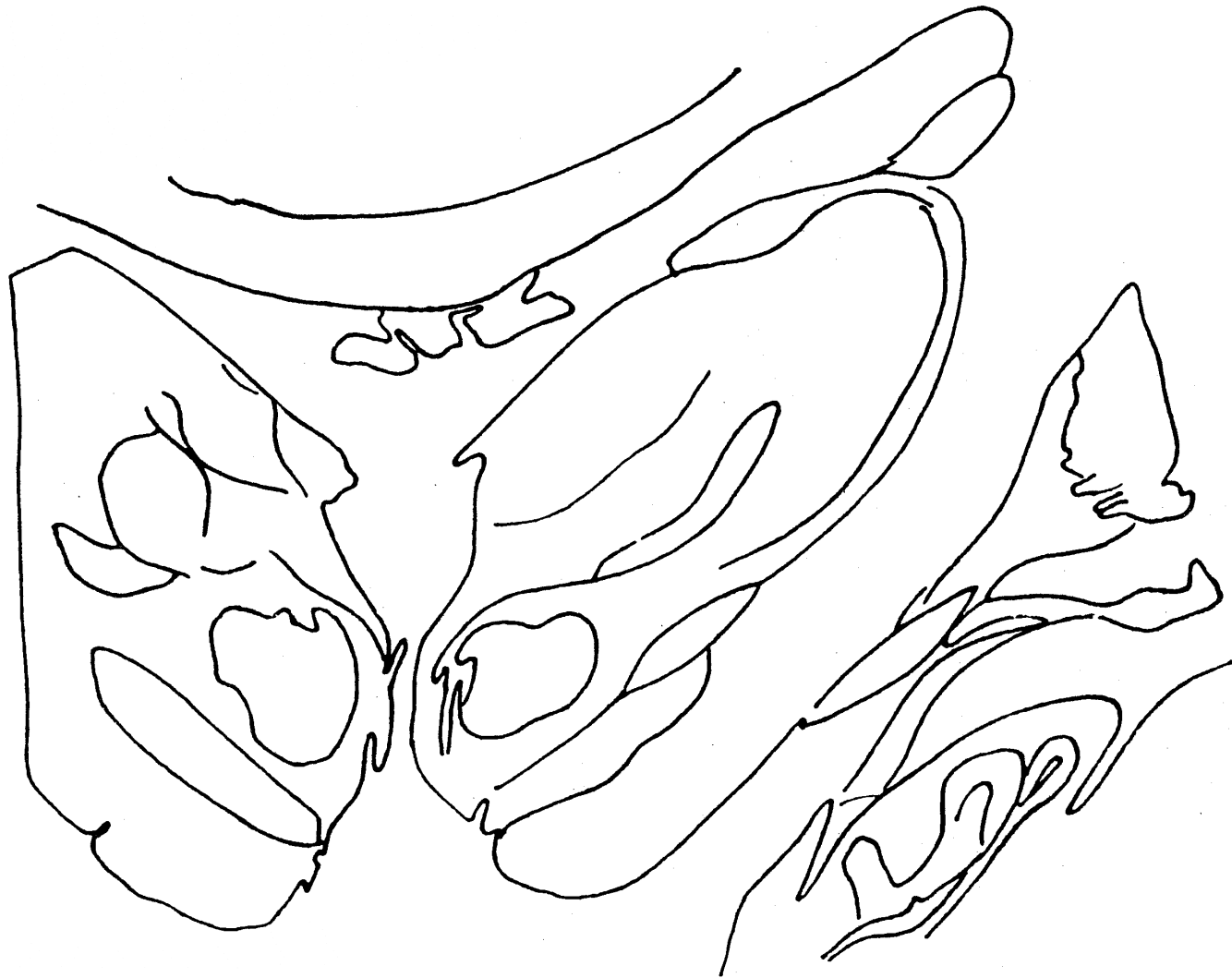

Slide 37

Ventral Posterior Thalamic Nucleus



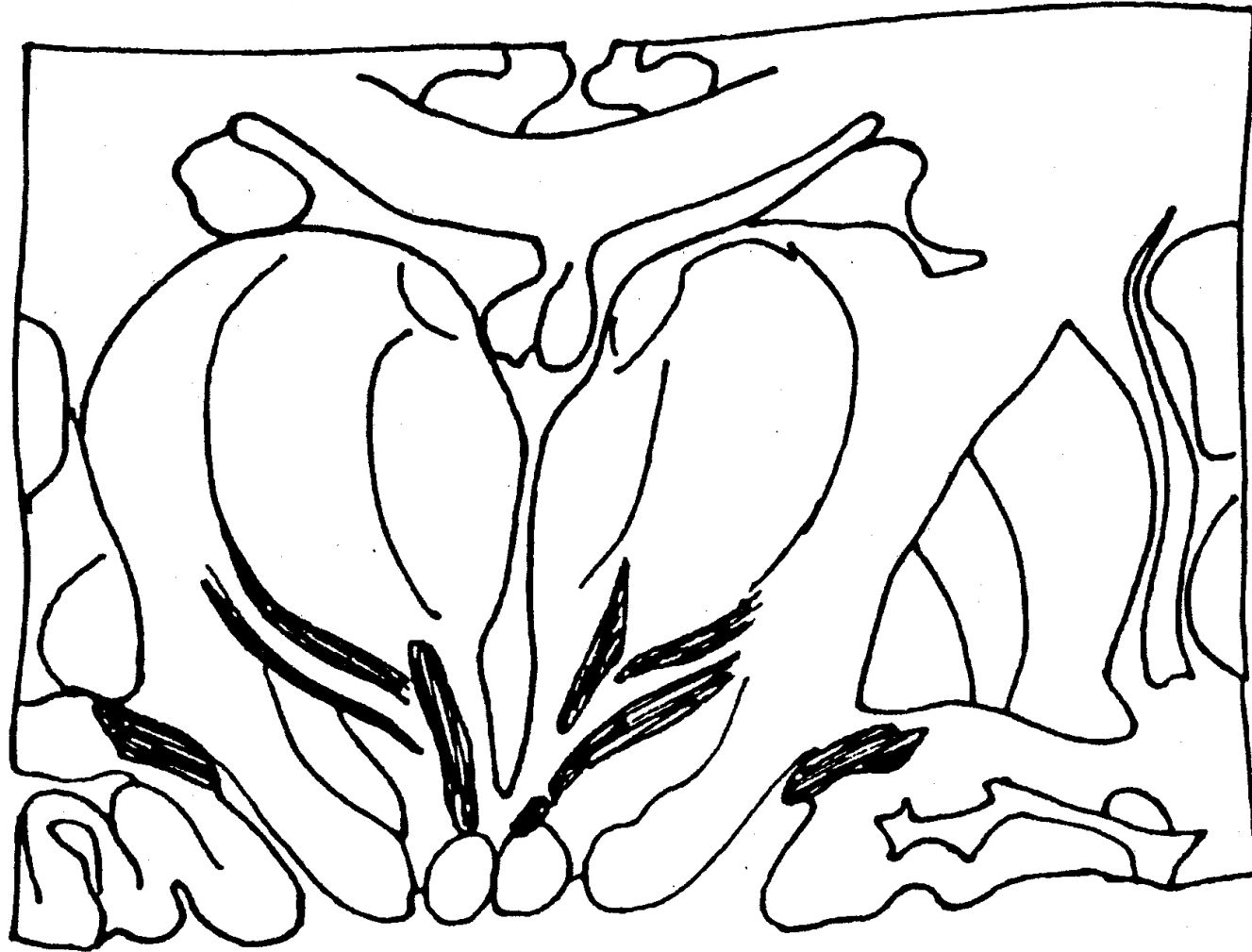

Slide 39
Mammillary Body



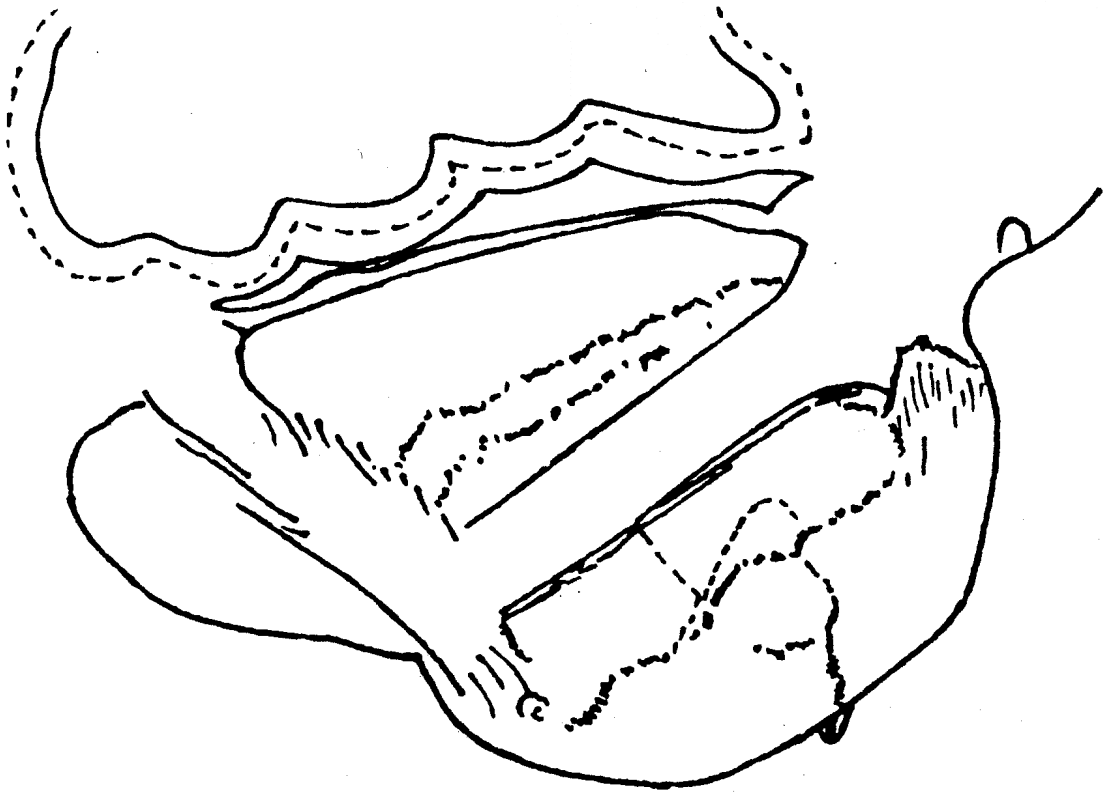

Slide 51
Horizontal Section